

CASE #1

Patient#: 7810

Age: 51 F

Diagnosis: Reflex Sympathetic Dystrophy - Lesion

Initial



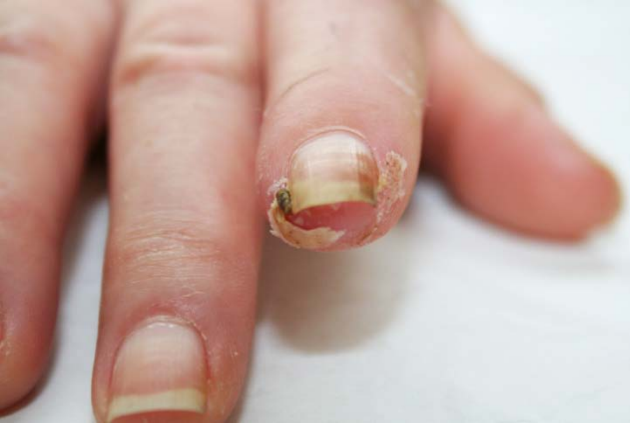

After 4 Treatments



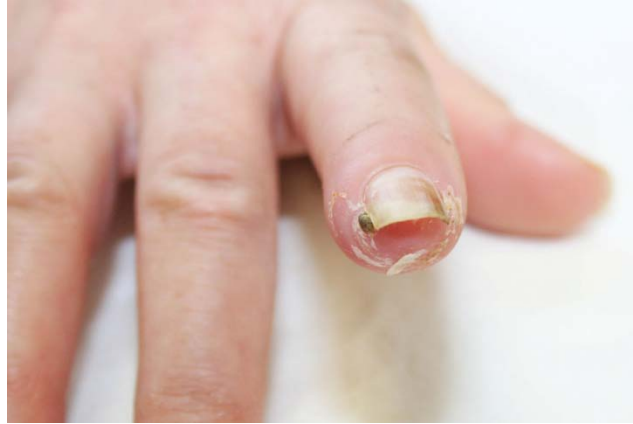

After 10 Treatments



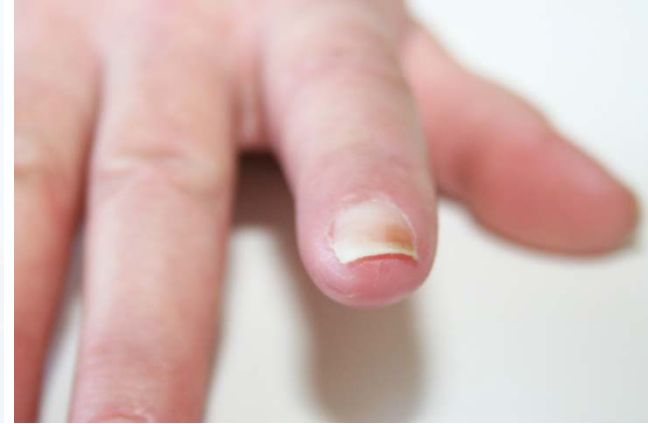

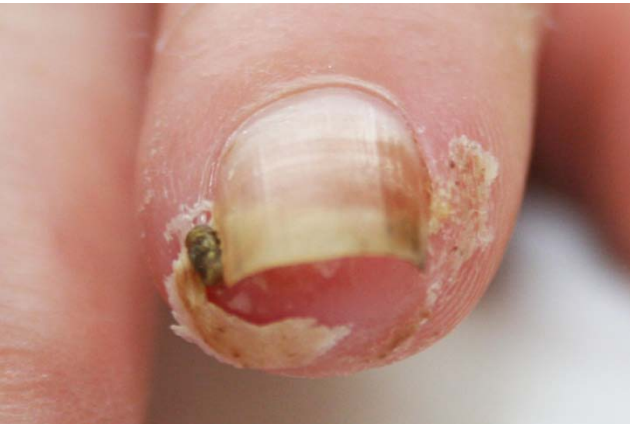

09/24/2010



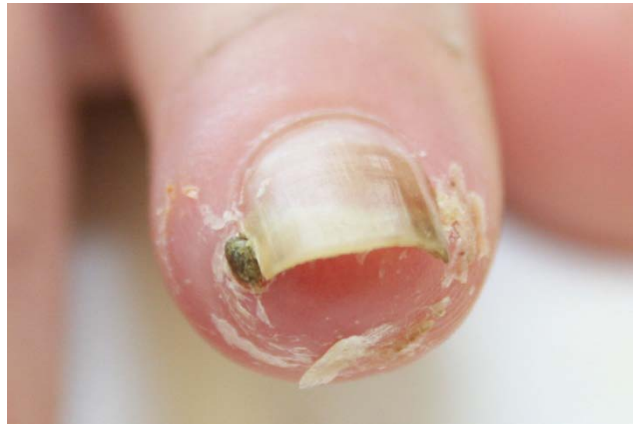

10/04/2010



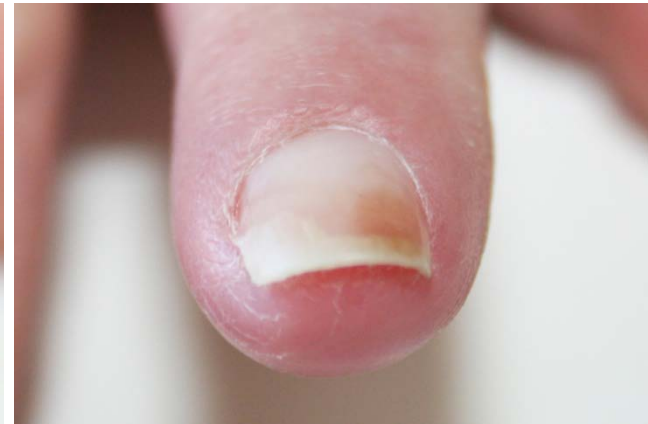

11/01/2010

CASE #2

Patient#: 7108

Age: 32 M

Diagnosis: Chronic Wound (Osteomyelitis, Post-Surgery)

After 4 Treatments



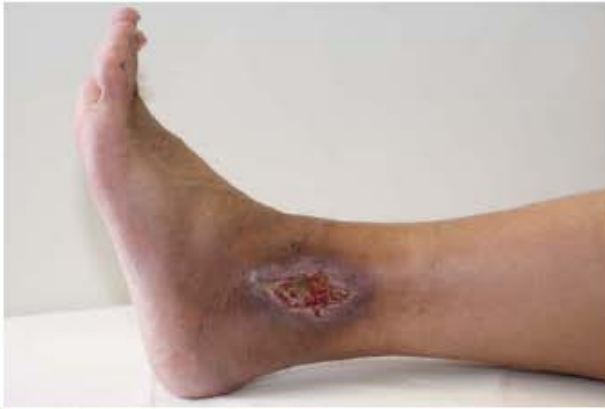

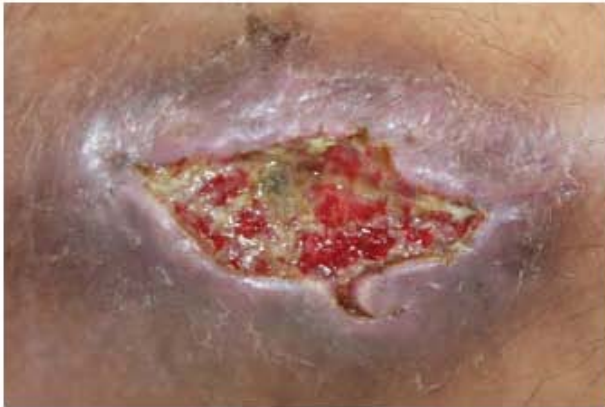

10/14/2009

Area: 8.47 cm²
Perimeter: 14.41 cm

Intermediate



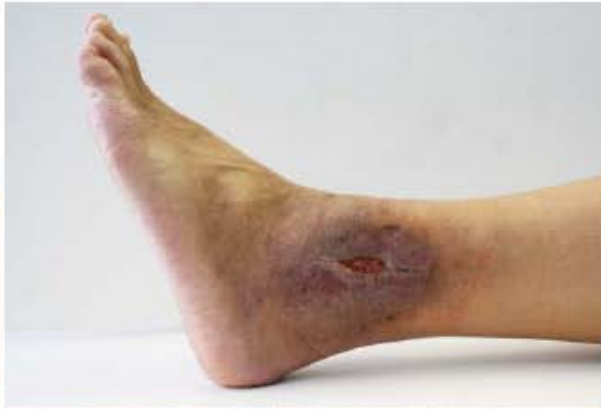

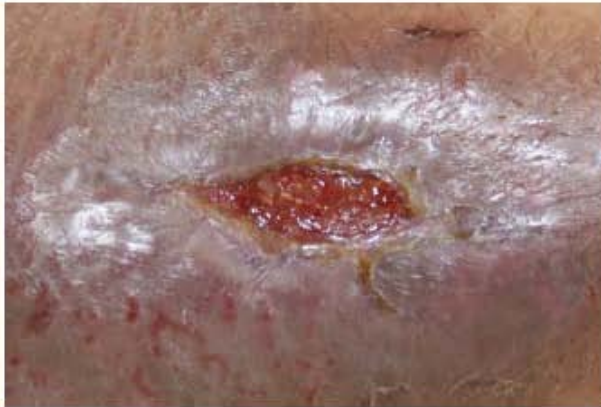

11/16/2009

Area: 2.30 cm²
Perimeter: 6.89 cm

Most Recent



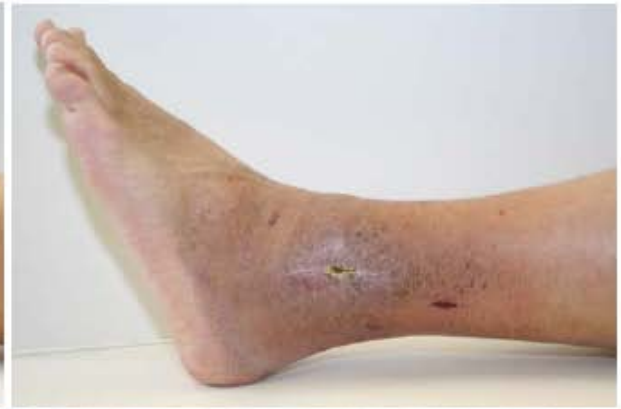

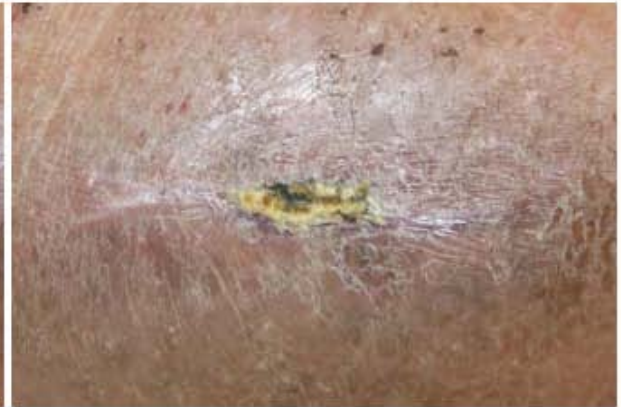

12/30/2009

Area: 1.07 cm²
Perimeter: 5.30 cm

Initial Measurement (10/09/2009)

Area: 9.36 cm²
Perimeter: 17.51 cm

CASE #3

Patient#: 4783

Age: 90 M

Diagnosis: Dermal Ulcers; Hemochromatosis; Peripheral Arterial Occlusive Disease

Initial



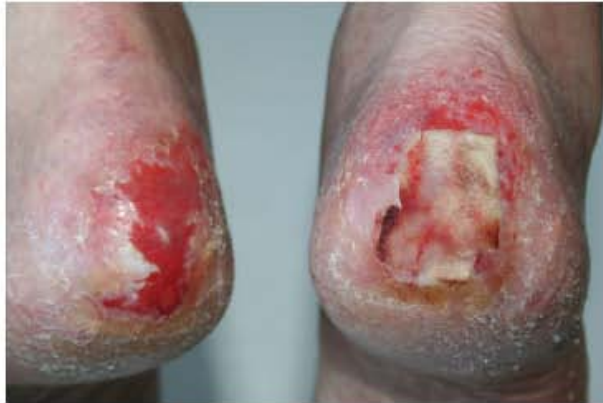

11/03/2006

Intermediate I



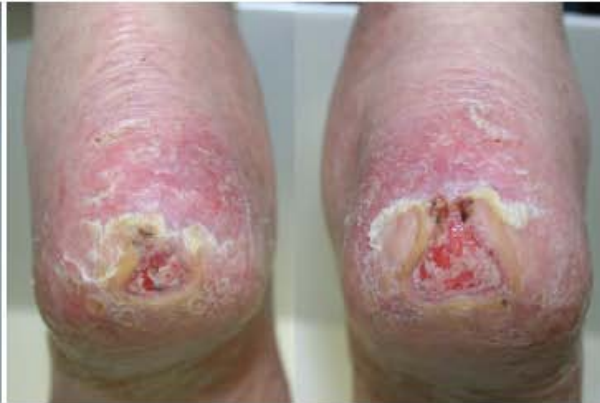

12/02/2006

Intermediate II



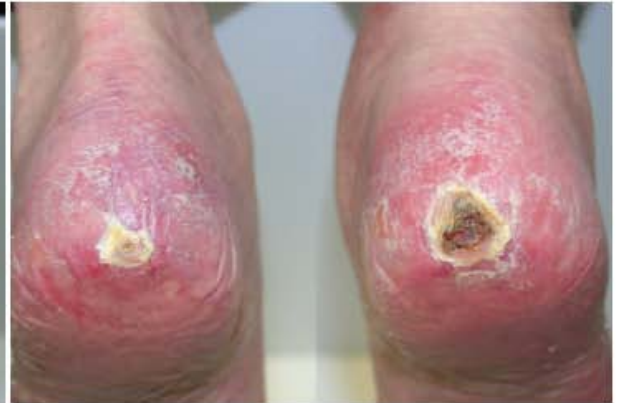

01/04/2007

Final



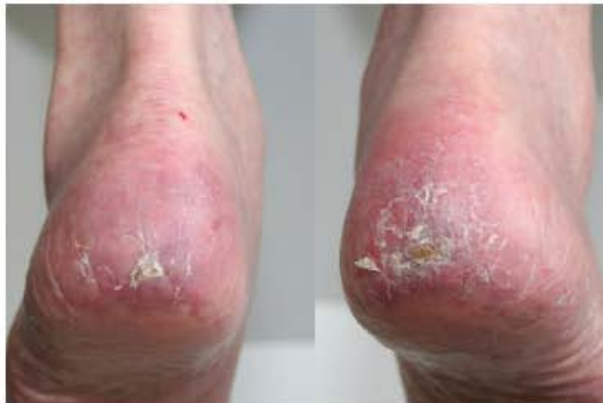

01/26/2007

Follow-up 1 Year Post Treatment



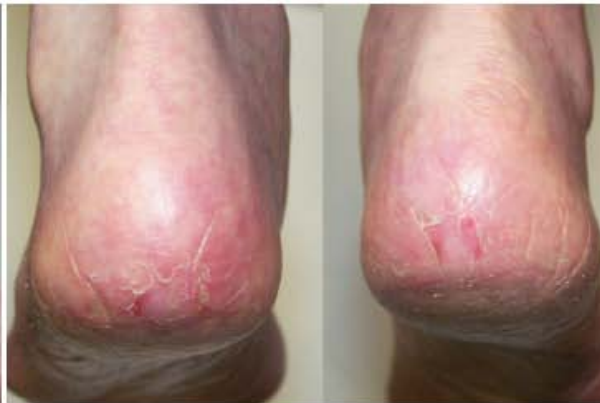

12/03/2007

Most Recent



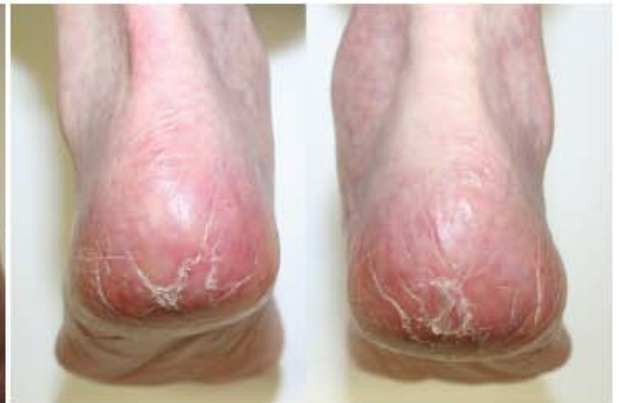

02/11/2009

CASE #4

Patient#: 5244

Age: 54 M

Diagnosis: Psoriasis

Initial

Intermediate

Most Recent



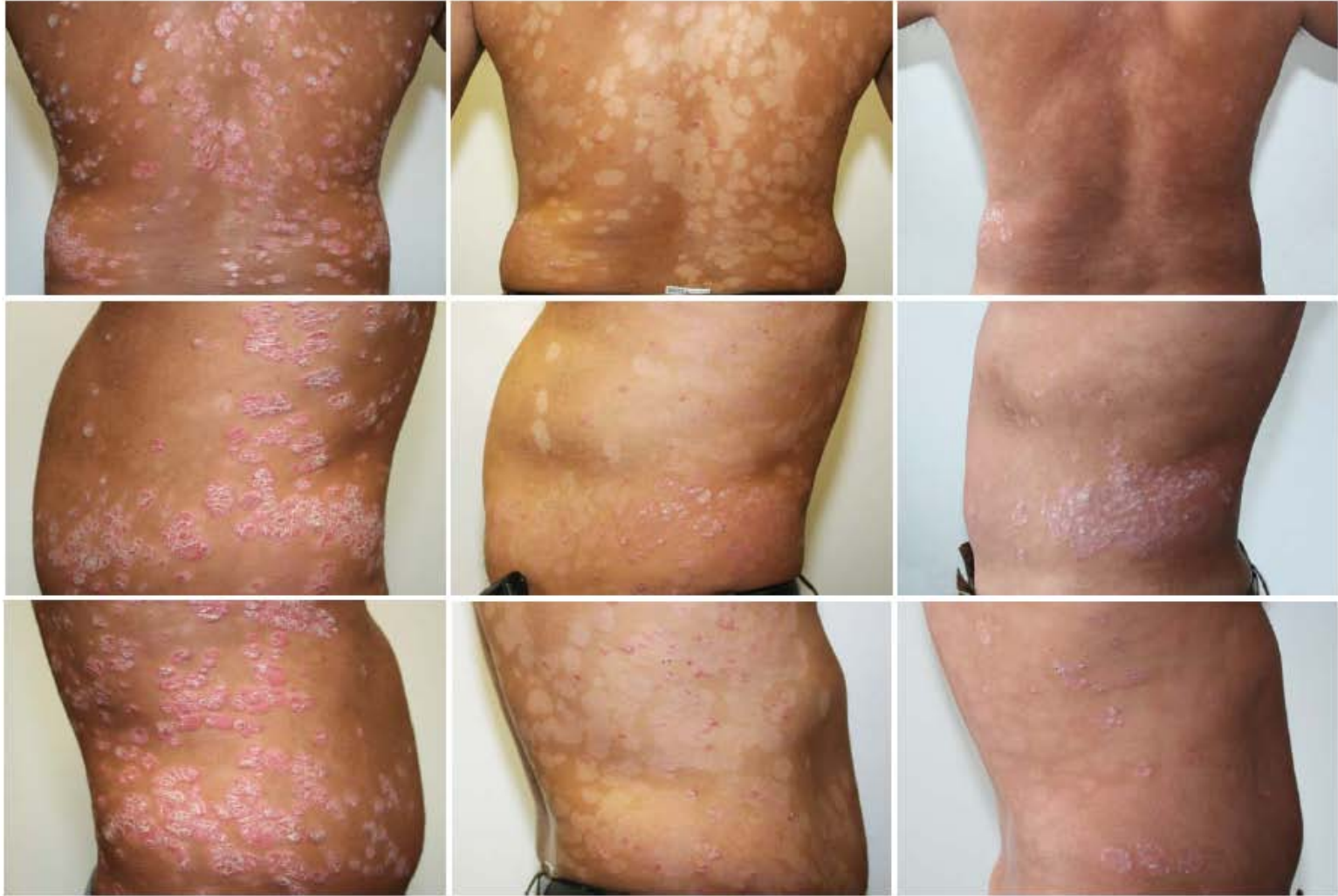

06/05/2007

10/02/2007

04/25/2008

CASE #5

Patient#: 5230

Age: 50 F

Diagnosis: Pre-gangrenous foot – multiple ulcers secondary to Diabetes Mellitus

Initial



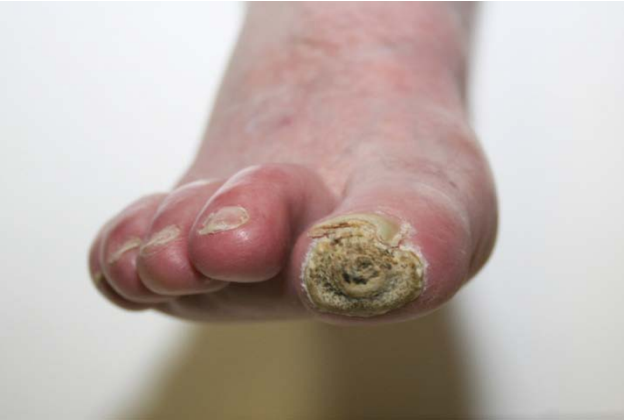

Intermediate



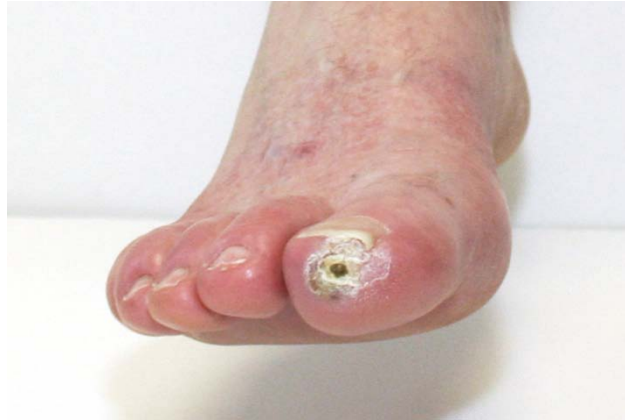

Most Recent



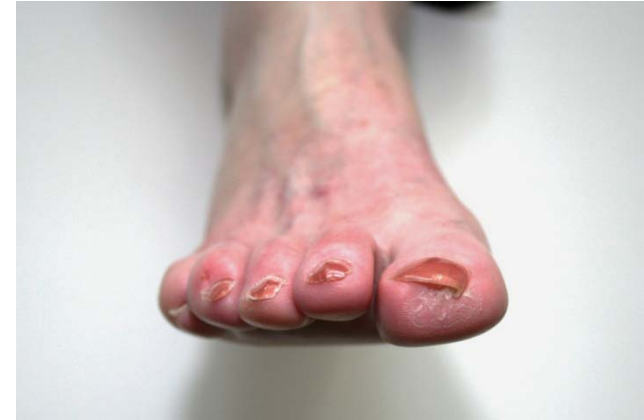

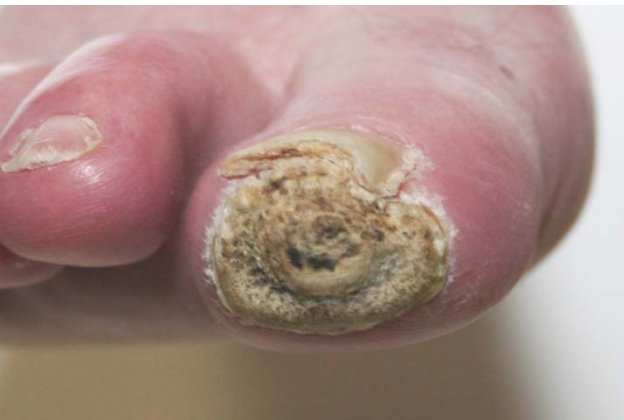

06/08/2007



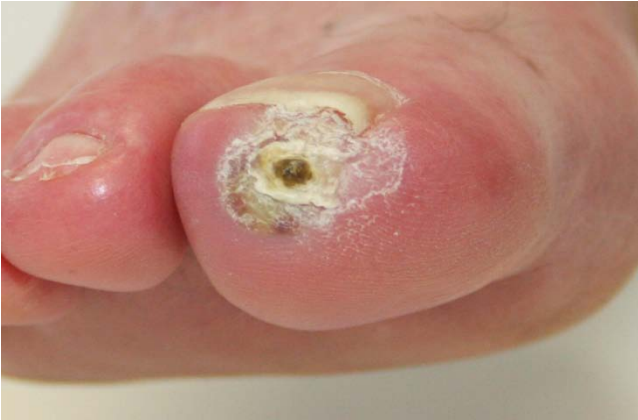

04/01/2008



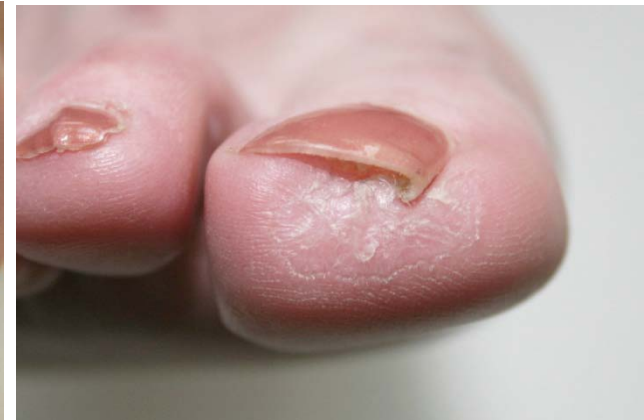

09/20/2008

CASE #6

Patient#: 365

Age: 77 M

Diagnosis: Herpes Zoster

Initial

After 4 Treatments

After 6 Treatments



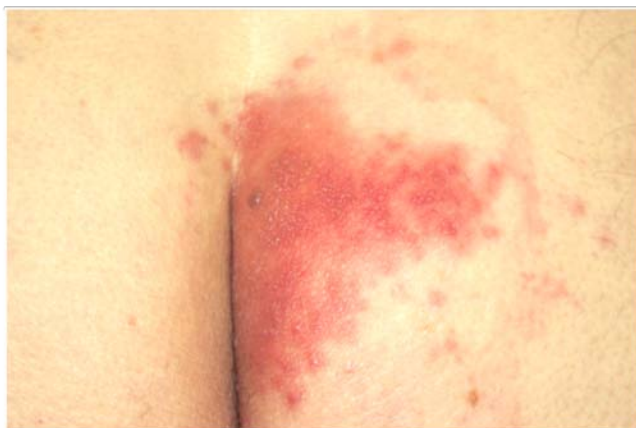

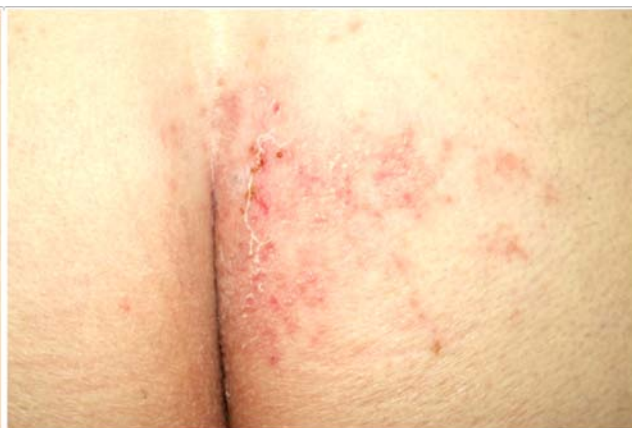

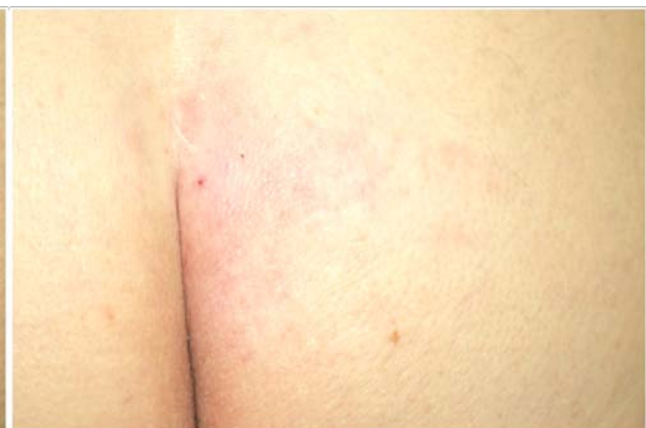

01/07/2011

01/12/2011

01/17/2011

CASE #7

Patient##: 5364

Age: 62 F

Diagnosis: Infected Ulcer w/ impending Gangrene, left heel; IDDM

Initial



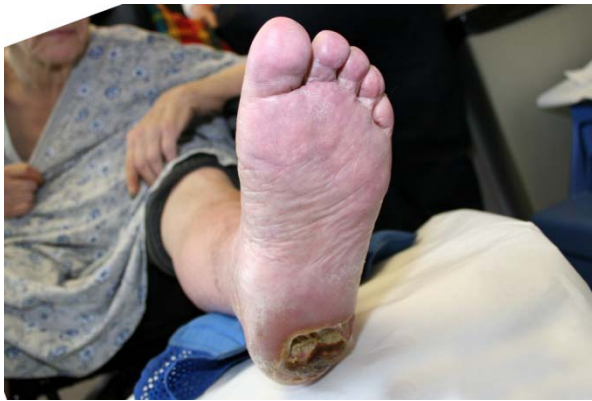

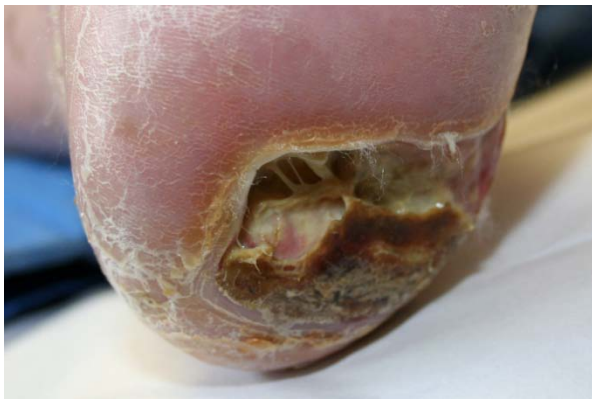

07/11/2007

Measurement

Length: 5.45 cm
Width: 2.85 cm
Area: 9.23 cm²
Perimeter: 13.57 cm

Intermediate



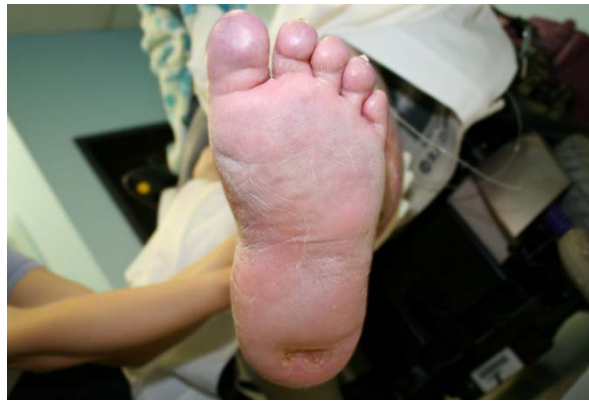

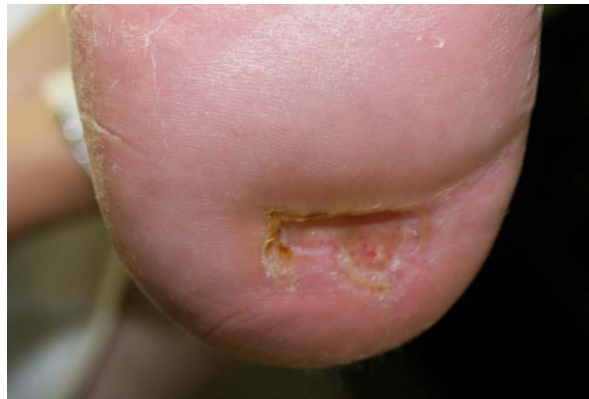

10/09/2008

Measurement

Length: 2.09 cm
Width: 1.12 cm
Area: 1.48 cm²
Perimeter: 5.71 cm

Most Recent



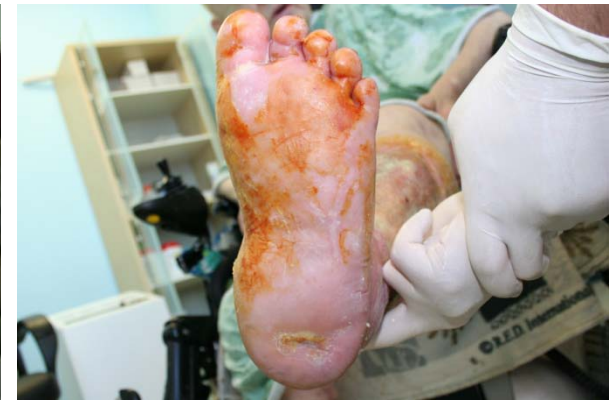

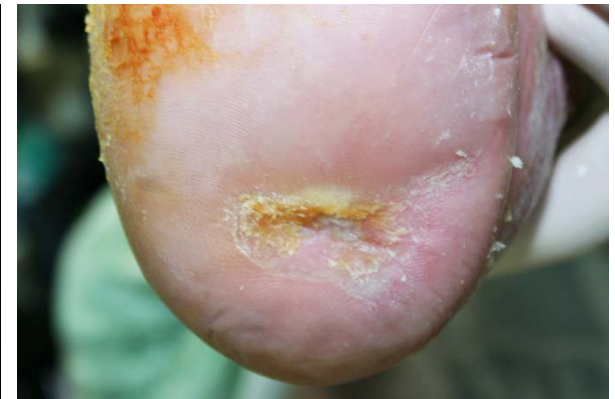

06/15/2009

Measurement

Length: 1.45 cm
Width: 0.43 cm
Area: 0.53 cm²
Perimeter: 3.39 cm

CASE #8

Patient#: RC908

Age: 60 F

Diagnosis: Reflex Sympathetic Dystrophy (Sudeck's Atrophy)

Initial

Intermediate

Most Recent



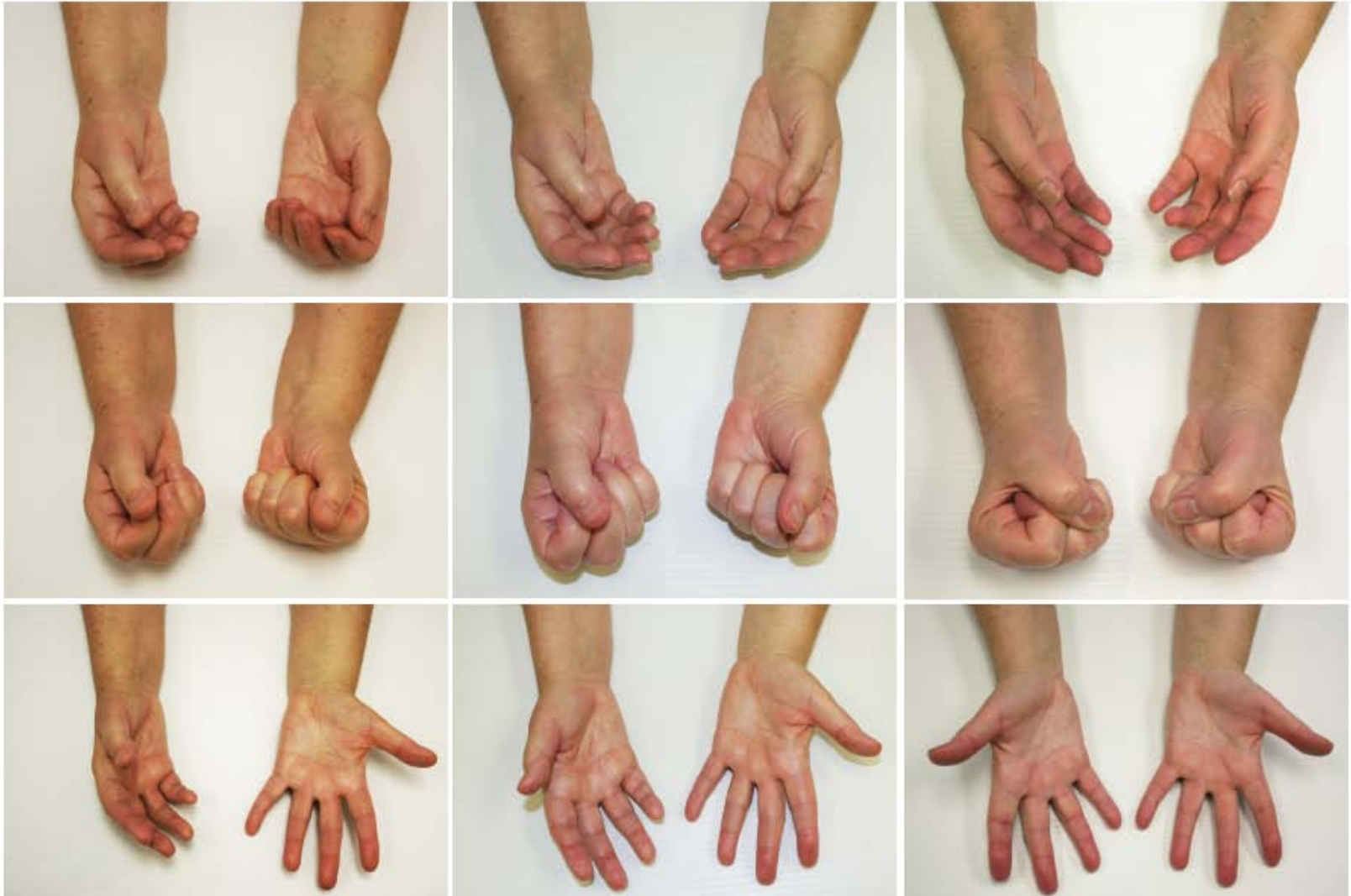

08/12/2009

08/14/2009

11/04/2009

CASE #9

Patient#: XXXX

Age: 64 F

Diagnosis: Partial Tear of Left Achilles Tendon



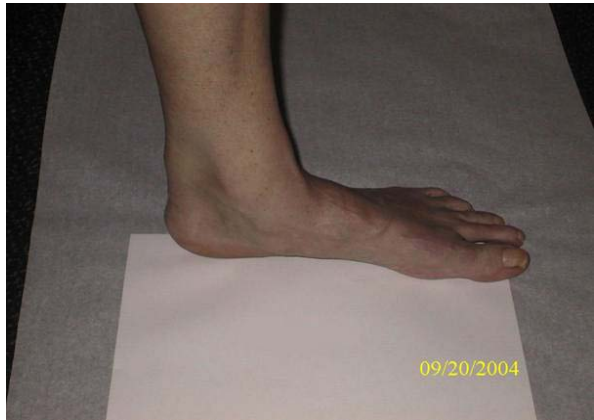

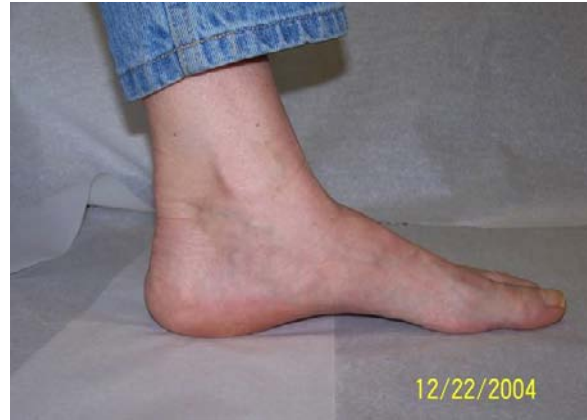

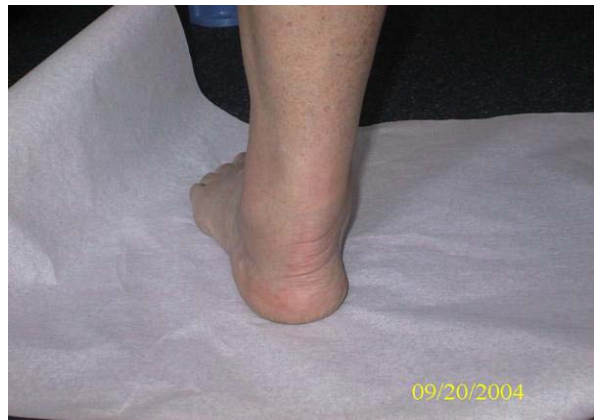

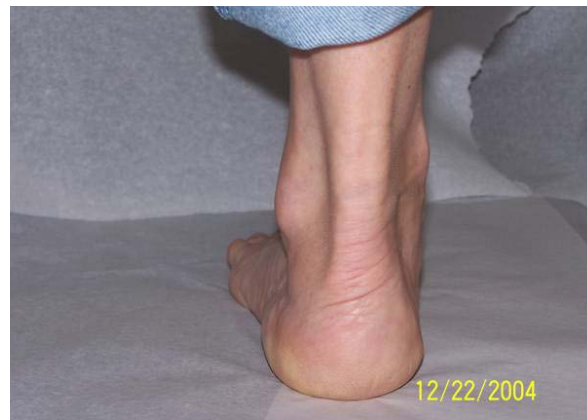

Initial

After 10 Treatments

Tenderness, edema,
partial loss of plantar flexion

100% function,
asymptomatic